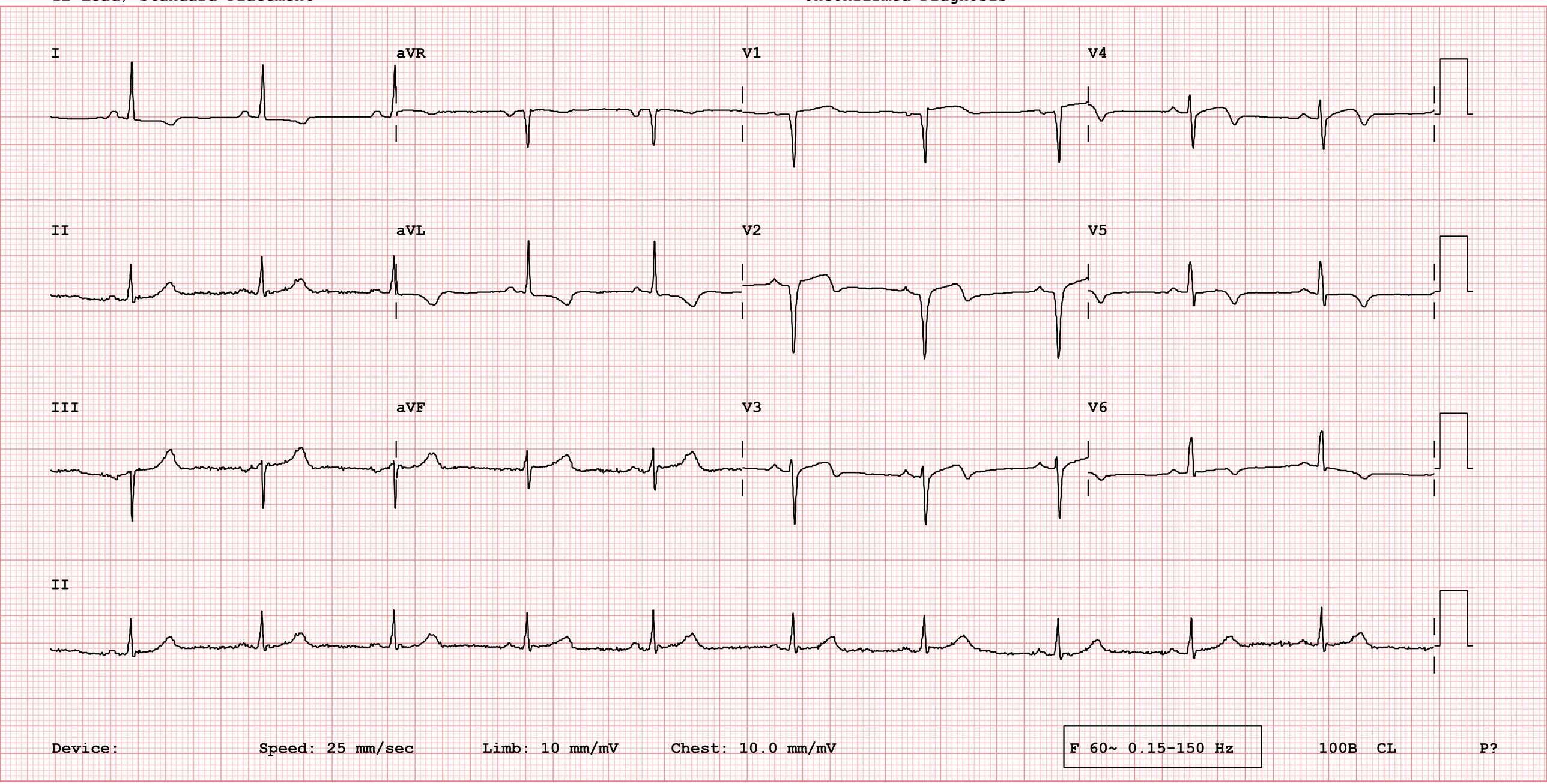
MATETI RAMULU 05/11/2022 10:48:02

59 Years Male SRINIVASA HEART CENTRE,HNK,WGL.

Rate	63	. SINUS RHYTHM	normal P axis, V-rate 50- 99
RR	952	. ANTEROSEPTAL INFARCT, AGE INDETERMINATE	Q >35mS, T neg, V1-V2
PR	147	. LATERAL LEADS ARE ALSO INVOLVED	lat Q or ST-T abnormalities
QRSD	75		
QT	401		
QTcB	411		
QTcF	408		
--AXIS--			
P	12		
QRS	5		
T	107		

- ABNORMAL ECG -

12 Lead; Standard Placement Unconfirmed Diagnosis



Device: Speed: 25 mm/sec Limb: 10 mm/mV Chest: 10.0 mm/mV F 60~ 0.15-150 Hz 100B CL P?